

ORAL PRESENTATION



Interstitial expansion in pressure overload left ventricular hypertrophy

Thomas A Treibel^{1*}, Steven K White^{1,2}, Daniel Sado¹, Filip Zemrak³, Sanjay M Banypersad¹, Andrew Flett¹, Mark Caulfield³, Anna S Herrey¹, Steffen E Petersen³, James Moon¹

From 16th Annual SCMR Scientific Sessions San Francisco, CA, USA. 31 January - 3 February 2013

Background

Diffuse myocardial fibrosis (DMF) is an important factor in cardiac disease, but until recently could only be accurately assessed with biopsy. We hypothesised that DMF measured by Equilibrium contrast CMR (EQ-CMR) is elevated in cardiac pressure overload (hypertension and aortic stenosis), that the degree of DMF will track the clinical severity of pressure overload and cardiac effects, and as such DMF may be a key biomarker in assessing the cardiac effects of pressure overload.

Methods

ECV measurement was by EQ-CMR. The T1 mapping sequence was ShMOLLI. The contrast agent was Gado-terate meglumine (Dotarem) at 0.1mmol/Kg (bolus) plus infusion at 15 minutes at 0.0011 mmol/kg/min. CMR was at 1.5T (Siemens Avanto):

ECV = $(1-\text{hematocrit})x (1/T1)\text{myo} \div (1/T1)\text{blood}.$

ECV was measured in 43 patients with isolated, wellcontrolled hypertension (median age 56, range 21 to 78, 55% male), 28 patients with severe aortic stenosis (AS) undergoing aortic valve replacement (median age 70, range 60 to 84, 71% male), and 50 healthy volunteers (median age 47, range 28 to 69, 58% male).

Results

ECV measurements were the lowest in the control group with significantly higher ECV values in hypertension and AS (0.261 versus 0.274 versus 0.296, $p \le 0.02$; Figure 1).

The mass index increased from normal to hypertension to AS (66 g/m² versus 85 g/m² versus 101 g/m², p<0.05; Figure 2), whereas the indexed left atrial area was only

significantly higher in AS (11.0 and 11.6 cm^2/m^2 versus 13.2 cm^2/m^2 , p<0.05); end-systolic and diastolic volumes were not significantly different among cohorts.

Conclusions

The myocardial ECV increases with the degree of left ventricular pressure overload hypertrophy.

Funding

British Heart Foundation; National Institute for Health Research.

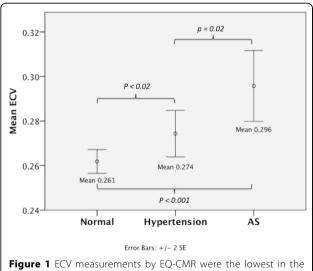

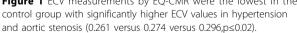

¹The Heart Hospital Imaging Centre, University College London, London, UK Full list of author information is available at the end of the article



© 2013 Treibel et al; licensee BioMed Central Ltd. This is an Open Access article distributed under the terms of the Creative Commons Attribution License (http://creativecommons.org/licenses/by/2.0), which permits unrestricted use, distribution, and reproduction in any medium, provided the original work is properly cited.

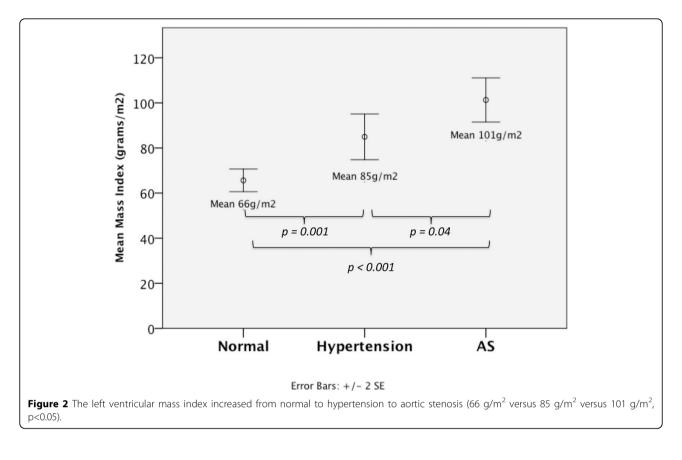

Author details

¹The Heart Hospital Imaging Centre, University College London, London, UK. ²The Hatter Cardiovascular Institute, University College London Hospitals NHS Trust, London, UK. ³Cardiovascular Biomedical Research Unit, Barts and the London School of Medicine and Dentistry, Queen Mary University of London, London, UK.

Published: 30 January 2013

doi:10.1186/1532-429X-15-S1-O92

Cite this article as: Treibel *et al.*: **Interstitial expansion in pressure overload left ventricular hypertrophy.** *Journal of Cardiovascular Magnetic Resonance* 2013 **15**(Suppl 1):O92.

Submit your next manuscript to BioMed Central and take full advantage of:

- Convenient online submission
- Thorough peer review
- No space constraints or color figure charges
- Immediate publication on acceptance
- Inclusion in PubMed, CAS, Scopus and Google Scholar
- Research which is freely available for redistribution

) BioMed Central

Submit your manuscript at www.biomedcentral.com/submit