

POSTER PRESENTATION

Open Access

Peripheral perfusion index measured using magnetohydrodynamic voltages in 3T MRI

Thomas S Gregory^{1*}, Ehud J Schmidt², Shelley H Zhang², Jonathan R Murrow³, Zion T Tse¹

From 17th Annual SCMR Scientific Sessions
New Orleans, LA, USA. 16-19 January 2014

Background

The Peripheral Perfusion Index (PFI) has been utilized for early detection of impaired organ perfusion in order to avoid tissue hypoxia, which could lead to organ failure [1]. A decrease in effective circulating blood volume, lowering of PFI levels, can cause vasoconstriction [2]. Strong MRI magnetic field (B_0) interactions with flowing blood plasma electrolytes produce a Magnetohydrodynamic voltage (VMHD) [3]. We hypothesized that a processing method which derives VMHD at different segments of the body could provide a direct indicator for PFI as well as local perfusion levels in various body regions. Existing methods for PFI estimation include Pulse Oximetry (PO) and differential temperature recordings, both of which are indirect measurements [4].

Methods

A GE digital-IT ECG recording system modified to be MRI-compatible [5] was used to record the 12-lead ECG of a volunteer subject at 3T. The subject was moved in 10-cm increments from the scanner fringe fields, 150 cm from the isocenter, until the heart was positioned at the

isocenter (Figure 1). 12-lead ECG traces were converted into Vectorcardiograms (VCG) using an inverse Dower transform [6], VMHD vectors were extracted through subtraction of VCGs obtained in and outside the MRI [5], and time-integration of VMHD over the S-T segment was performed as a beat-to-beat metric for a Global Peripheral Perfusion (GP) index [5]. The GP metric is attributed to the Segmental Peripheral Perfusion (SP) of different body segments under varying magnetic field strength (BX); therefore a linear decomposition matrix, was applied to resolve the SP metric (Figure 2a-c). Reported SP values at different body segments were scaled to 3T for comparison (Figure 2d), and PFI was computed as the ratio of aortic and extremity SP [4,7].

Results

SP varied over different body segments, with major blood vessels corresponding to greater changes in SP (Figure 1d). Fluctuations in SP were observed at the thigh-hip complex, kidneys, aorta, and head, which were attributed to the common iliac, renal, aortic, and carotid arteries, respectively. When the direction of the blood flow aligned

¹College of Engineering, University of Georgia, Athens, Georgia, USA
Full list of author information is available at the end of the article

(a) Precordial Electrode (V4) at each displacement level, where d is the distance from the heart to the isocenter of the MRI



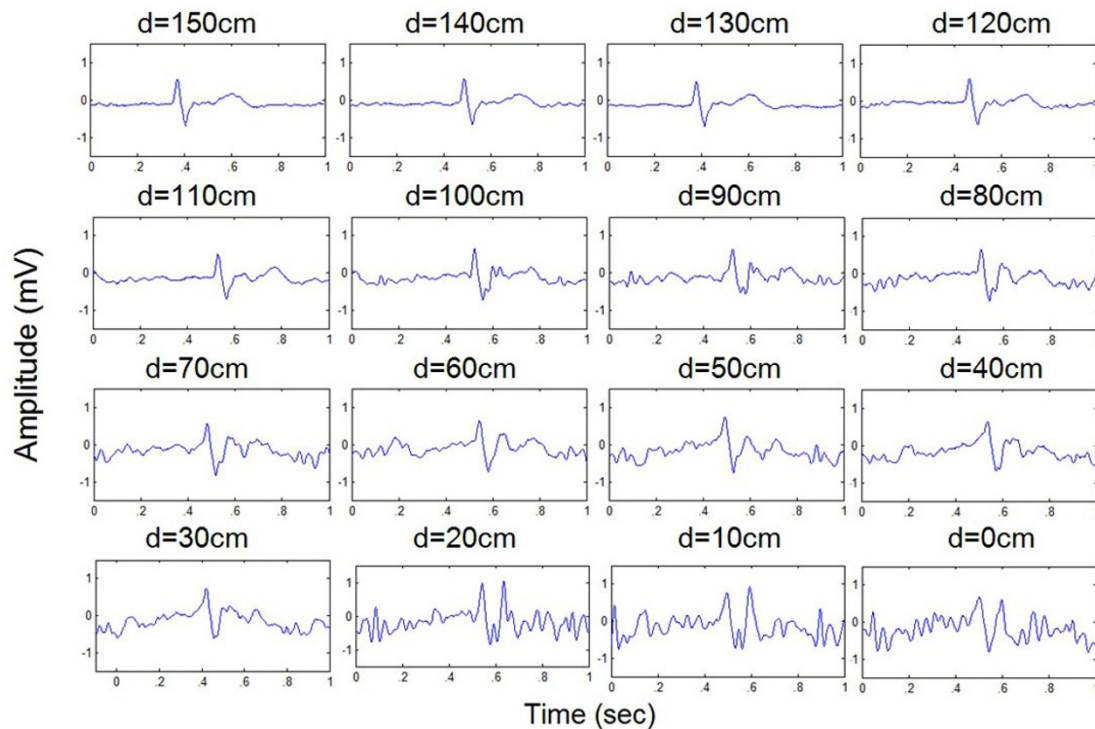

(b) Diagram of Experimental Procedure

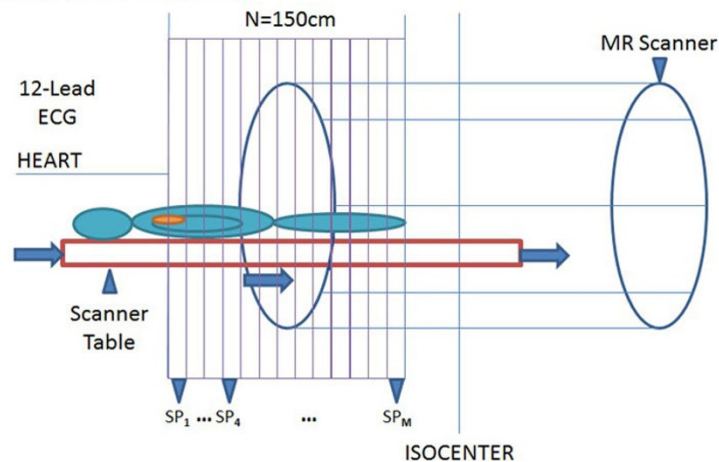

Figure 1 Recording of raw data for MHD perfusion mapping.

with B_0 , SP was minimized, such as in the case of the abdominal aorta (Figure 1d). PFI was determined to be 1.98, within the normal range of 1.18-2.5 [1].

Conclusions

VMHD processing using this method exhibits characteristic SP patterns and perfusion levels for each body segment.

Measured PFI levels were comparable to normal values. Future work includes comparison of the processing result with paired PO-based PFI measurements.

Funding

NIH U41-RR019703, NIH R03 EB013873-01A1, SBIR-1 R43 HL110427-01.

(a) Local field strength B_x as a function of distance from the isocenter [8].



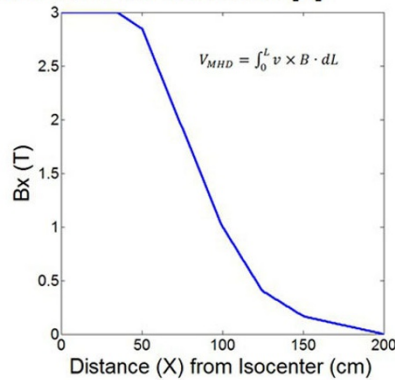

(b) Equation Notations

Global Peripheral Perfusion:
 $GP = \|\| GP_X \quad GP_Y \quad GP_Z \|\|$

where

$$GP_i = \int_S^T VCG_i dt, \text{ where } i=X,Y,Z$$

Ratio of Local Field Strength at X to 3T

$$W_x = \frac{B_x}{B_0}$$

Where

B_0 is 3T and B_x is measured from (a)

(c) Scaling Matrix from 0 to N cm displacement and for 1 to M body regions, where W is the weighting or scaling term. (N=150cm, M=16)

$$\begin{bmatrix} W_{1,x=0} & W_{2,x=0} & W_{3,x=0} & \dots & W_{M,x=0} \\ W_{1,x=10} & W_{2,x=10} & W_{3,x=10} & \dots & W_{M,x=10} \\ W_{1,x=20} & W_{2,x=20} & W_{3,x=20} & \dots & W_{M,x=20} \\ \vdots & \vdots & \vdots & \ddots & \vdots \\ W_{1,x=N} & W_{2,x=N} & W_{3,x=N} & \dots & W_{M,x=N} \end{bmatrix} \begin{bmatrix} SP_1 \\ SP_2 \\ SP_3 \\ \vdots \\ SP_M \end{bmatrix} = \begin{bmatrix} GP_{x=0} \\ GP_{x=10} \\ GP_{x=20} \\ \vdots \\ GP_{x=N} \end{bmatrix}$$

(d) SP calculated for each body region with B_0 in the inferior-superior (feet-head) direction (**PFI = 1.98**).

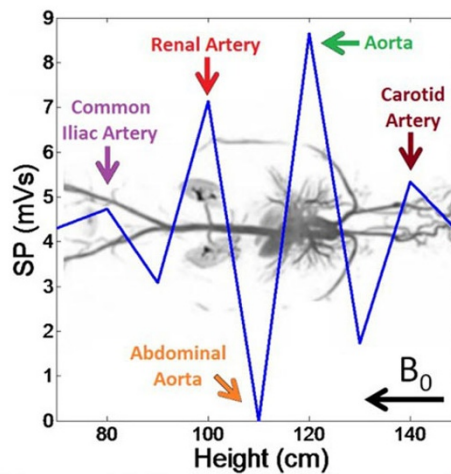

Figure 2 Distribution of segmental peripheral perfusion at different part of the body overlaid with an MRI angiography [9] showing major vasculature in a human body.

Authors' details

¹College of Engineering, University of Georgia, Athens, Georgia, USA.
²Brigham and Women's Hospital, Boston, Massachusetts, USA. ³GRU-UGA Medical Partnership, University of Georgia, Athens, Georgia, USA.

5. Tse: *MRM* 2013.
6. Dower: CC 1980.
7. Granelli: *ActaPaediatrica* 2007.
8. Kannala : *PhyMedBio* 2009.
9. Radprax : 2013.

Published: 16 January 2014

References

1. Lima: *CritCareMed* 2002.
2. Ibsen: *DisChest* 1967.
3. Gupta: *IEEETransBioMedEng* 2008.
4. Ridling: *PediatrNurs* 2009.

doi:10.1186/1532-429X-16-S1-P156

Cite this article as: Gregory et al.: Peripheral perfusion index measured using magnetohydrodynamic voltages in 3T MRI. *Journal of Cardiovascular Magnetic Resonance* 2014 **16**(Suppl 1):P156.