

ORAL PRESENTATION



Right ventricle anatomy can predict new onset ventricular tachycardia in patients with repaired tetralogy of Fallot

Beatrice Bonello^{2,1*}, Aleksander Kempny³, Anselm Uebing³, Wei Li³, Philip J Kilner², Gerhard Diller³, Dudley Pennell², Daryl Shore³, Sabine Ernst³, Michael Gatzoulis³, Sonya V Babu-Narayan²

From 16th Annual SCMR Scientific Sessions San Francisco, CA, USA. 31 January - 3 February 2013

Background

Repaired tetralogy of Fallot (rtoF) patients are at risk ventricular tachyarrhythmia and sudden cardiac death. Risk stratification for arrhythmia remains difficult.

We aimed to investigate whether cardiac anatomy and function assessed by cardiac magnetic resonance imaging (CMR) predict arrhythmia.

Methods

One-hundred-and-fifty-four adults with rtoF, median age 30.8 (21.9-40.2) years, were studied with a standardised protocol including cardiovascular magnetic resonance (CMR) and prospectively followed-up over median 5.6 (4.6-7.0) years for the pre-specified endpoints of new-onset ventricular tachyarrhythmia (sustained ventricular tachycardia/ventricular fibrillation).

Results

Nine patients had ventricular tachyarrhythmia (6%) during follow-up. Patients who developed ventricular tachyarrhythmia were older (42.5 [34.9-50.2] vs. 29 [21-40] years; p=0.01), had a later repair (12.8 [6.2-13.9] vs. 4.4 [2-8] years; p=0.02), larger akinetic right ventricular outflow track (RVOT) region (Figure) (length 55 [34-60] vs. 30 [20-40] mm; p=0.002) and a lower RV ejection fraction (42 [40-52] vs. 53 [51-55] %; p=0.01), compared to the other patients. On univariate Cox analysis, RVOT akinetic region length and RV ejection fraction were predictive of ventricular tachyarrhythmia. On stepwise Cox regression analysis, the RVOT akinetic region length was the only remaining predictor (Hazard ratio 1.05, 95% Confidence

 $^{\rm 2}{\rm CMR}$ Department, Royal Brompton Hospital, London, UK Full list of author information is available at the end of the article

Interval 1.01-1.08 per mm; p=0.004). The survival ROC curve analysis indicated a cut-off value of 30mm as a predictor of VA during 6 year follow-up with an AUC of 0.77, sensitivity of 83% and specificity of 61%. RVOT akinetic area length >30mm predicted reduced VA-free survival (Logrank p=0.002).

Conclusions

Conclusions: RVOT akinetic region length predicts ventricular arrhythmia in late follow-up of rtoF. This is simple,

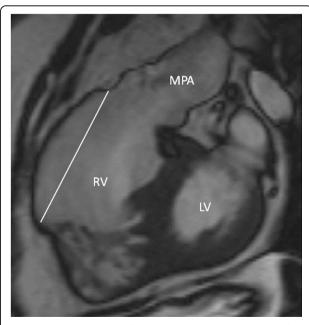

Figure 1 Cine steady state free precession right ventricular outflow track view showing a large akinetic area (50 mm).



© 2013 Bonello et al; licensee BioMed Central Ltd. This is an Open Access article distributed under the terms of the Creative Commons Attribution License (http://creativecommons.org/licenses/by/2.0), which permits unrestricted use, distribution, and reproduction in any medium, provided the original work is properly cited. feasible measurements for inclusion in serial surveillance and risk stratification of rtoF patients.

Funding

British Heart Foundation Fellowship (SVB-N).

French Federation of Cardiology (BB).

Unrestricted Actelion educational grant (GD).

The study was supported by the NIHR Cardiovascular Biomedical Research Unit of Royal Brompton and Harefield NHS Foundation Trust and Imperial College London.

Author details

¹CHU Timone Marseille, Marseille, France. ²CMR Department, Royal Brompton Hospital, London, UK. ³Congenital Heart Disease, Royal Brompton Hospital, London, UK.

Published: 30 January 2013

doi:10.1186/1532-429X-15-S1-O100

Cite this article as: Bonello *et al.*: **Right ventricle anatomy can predict new onset ventricular tachycardia in patients with repaired tetralogy of Fallot.** *Journal of Cardiovascular Magnetic Resonance* 2013 **15**(Suppl 1): 0100

Submit your next manuscript to BioMed Central and take full advantage of:

- Convenient online submission
- Thorough peer review
- No space constraints or color figure charges
- Immediate publication on acceptance
- Inclusion in PubMed, CAS, Scopus and Google Scholar
- Research which is freely available for redistribution

BioMed Central

Submit your manuscript at www.biomedcentral.com/submit