

WORKSHOP PRESENTATION



BOLD contrast: A challenge for cardiac image analysis

Ilkay Oksuz², Marco Bevilacqua⁴, Anirban Mukhopadhyay², Rohan Dharmakumar³, Sotirios Tsaftaris^{1,2*}

From 19th Annual SCMR Scientific Sessions Los Angeles, CA, USA. 27-30 January 2016

Background

Blood oxygen level dependent (BOLD) imaging of the heart has been shown to assess ischemia at rest or benign non-invasive stress. However, since BOLD changes are not readily visible to the naked eye, post processing and analysis is necessary. But, BOLD contrast is modulated by the presence of disease and also by the imaging protocol and sequence, posing significant challenges in creating robust algorithms for analyzing such data.

We discuss recent approaches for automatically segmenting and registering cardiac-phase resolved CP-BOLD MRI studies.

Methods

We use CP-BOLD data from controlled canine (10) experiments imaged at rest, under baseline and severe LAD occlusion (ischemia). We delineate manually all myocardial borders to have ground truth. Based on these delineations we learn dictionaries (examples shown in Figure 1a) to describe a given patch (a small square image block) with as few (ie., sparse) linear combinations of templates as possible. The coefficients of those combinations form a feature vector for each patch, and can describe it while remaining unaffected by the BOLD contrast. We use such feature vectors for myocardial segmentation by optimizing a non-linear

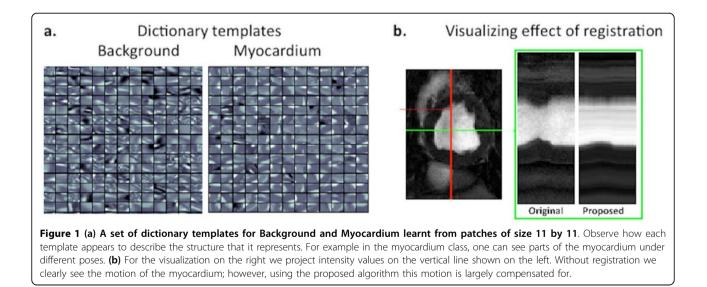

¹The University of Edinburgh, Edinburgh, United Kingdom Full list of author information is available at the end of the article



© 2016 Oksuz et al. This is an Open Access article distributed under the terms of the Creative Commons Attribution License (http:// creativecommons.org/licenses/by/4.0), which permits unrestricted use, distribution, and reproduction in any medium, provided the original work is properly cited. The Creative Commons Public Domain Dedication waiver (http://creativecommons.org/publicdomain/ zero/1.0/) applies to the data made available in this article, unless otherwise stated.

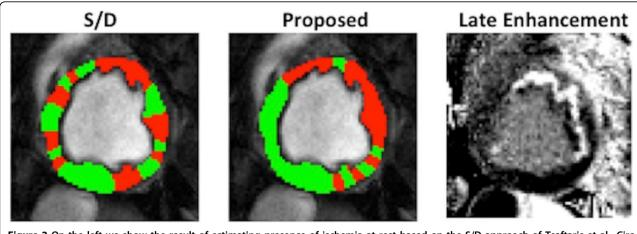

Figure 2 On the left we show the result of estimating presence of ischemia at rest based on the S/D approach of Tsaftaris et al., Circ Imaging, 2013, which relies on the ratio of intensity at systole over diastole. In the middle we show the outcome when using the algorithms presented here to register the myocardium and find correspondences across the cardiac cycle and use those correspondences within the framework developed by Bevilacqua et al, IEEE Trans. Med. Imaging, 2015. On the right we show for the same canine a late enhancement image obtained after 3 hours of occlusion and during reperfusion, confirming the presence of an infarcted territory close to the LAD. Our algorithm captures well the corresponding area at risk, much better than S/D.

classifier but also for non-linear registration to correct for myocardial motion in this cine-type acquisition. We define, and use within our algorithm, a new similarity metric that compares how close those features are between patches belonging to target and reference images.

Evaluation

We follow a leave 1 out crossvalidation strategy: we use 9 canines to learn dictionaries and we use our methods to segment and register the images of the other canine. (We do this separately for baseline and ischemia). We use the Dice metric that measures overlap between the automatically obtained segmentation vs. the ground truth. We use Dice to also evaluate registration by propagating the segmentation mask of end diastole (reference) of the cardiac cycle to all others (target) and compare the propagated mask with the one in the ground truth.

Results

Our segmentation approach achieves on average (std) a dice score of 75(2) at baseline and 71(2) during ischemia. Our registration, on average achieves a Dice score of 66(9) for baseline and 60(13) for ischemia. Compared to methods from the literature we are 20%, and 5% better in segmentation and registration accuracy respectively. Figure 1b, shows that registration can compensate for myocardial motion.

Figure 2 illustrates how we can better detect ischemia by incorporating via registration information across the cardiac cycle.

Conclusions

We outlined a series of algorithms that can segment, register and analyze these datasets. While more evaluation is necessary, BOLD does provide unique opportunities to study the heart without any contrast and stress.

Authors' details

¹The University of Edinburgh, Edinburgh, United Kingdom. ²IMT Lucca, Lucca, Italy. ³Cedars-Sinai Medical Center, Los Angeles, CA, USA. ⁴University of Bordeaux, Bordeaux, France.

Published: 27 January 2016

References

- 1. Tsaftaris, et al: Circ Imaging 2013.
- 2. Mukhopadhyay, et al: FIMH 2015.
- 3. Mukhopadhyay, et al: MICCAI 2015.
- 4. Oksuz, et al: MICCAI 2015.
- 5. Bevilacqua, et al: IEEE Trans Med Imaging 2015.

doi:10.1186/1532-429X-18-S1-W27

Cite this article as: Oksuz et al.: BOLD contrast: A challenge for cardiac image analysis. Journal of Cardiovascular Magnetic Resonance 2016 18 (Suppl 1):W27.

Submit your next manuscript to BioMed Central and take full advantage of:

- Convenient online submission
- Thorough peer review
- No space constraints or color figure charges
- Immediate publication on acceptance
- Inclusion in PubMed, CAS, Scopus and Google Scholar
- Research which is freely available for redistribution

Submit your manuscript at www.biomedcentral.com/submit

BioMed Central