

CORRECTION

Open Access



# Correction to: Cardiovascular magnetic resonance native $T_2$ and $T_2^*$ quantitative values for cardiomyopathies and heart transplantations: a systematic review and meta-analysis

G. J. H. Snel<sup>1\*</sup>, M. van den Boomen<sup>1,2</sup>, L. M. Hernandez<sup>1</sup>, C. T. Nguyen<sup>2,3</sup>, D. E. Sosnovik<sup>2,3,4</sup>, B. K. Velthuis<sup>5</sup>, R. H. J. A. Slart<sup>6,7</sup>, R. J. H. Borra<sup>1,6</sup> and N. H. J. Prakken<sup>1</sup>

**Correction to: J Cardiovasc Magn Reson (2020) 22: 34**  
<https://doi.org/10.1186/s12968-020-00627-x>

In the original publication [1] of this article there was a typesetting error in Figs. 5 and 6. The captions were correct, but the figures were swapped.

In this correction article the corrected figures are published. The original article has been updated.

The publisher apologizes to the authors & readers for the inconvenience.

Published online: 15 June 2020

## Reference

1. Snel GJH, van den Boomen M, Hernandez LM, et al. Cardiovascular magnetic resonance native  $T_2$  and  $T_2^*$  quantitative values for cardiomyopathies and heart transplantations: a systematic review and meta-analysis. *J Cardiovasc Magn Reson*. 2020;22:34. <https://doi.org/10.1186/s12968-020-00627-x>.

## Author details

<sup>1</sup>Department of Radiology, University Medical Center Groningen, University of Groningen, Hanzeplein 1, 9713, GZ, Groningen, The Netherlands.

<sup>2</sup>Department of Radiology, Athinoula A. Martinos Center for Biomedical Imaging, Massachusetts General Hospital, Harvard Medical School, 149 13th Street, Charlestown, MA 02129, USA. <sup>3</sup>Cardiovascular Research Center, Massachusetts General Hospital, Harvard Medical School, 149 13th Street, Charlestown, MA 02129, USA. <sup>4</sup>Division of Health Sciences and Technology, Harvard-MIT, 7 Massachusetts Avenue, Cambridge, MA 02139, USA.

<sup>5</sup>Department of Radiology, University Medical Center Utrecht, Heidelberglaan 100, 3584, CX, Utrecht, The Netherlands. <sup>6</sup>Department of Nuclear Medicine and Molecular Imaging, University Medical Center Groningen, University of Groningen, Hanzeplein 1, 9713, GZ, Groningen, The Netherlands.

<sup>7</sup>Department of Biomedical Photonic Imaging, University of Twente, Dienstweg 1, 7522, ND, Enschede, The Netherlands.

The original article can be found online at <https://doi.org/10.1186/s12968-020-00627-x>.

\* Correspondence: [g.j.h.snel@umcg.nl](mailto:g.j.h.snel@umcg.nl)

<sup>1</sup>Department of Radiology, University Medical Center Groningen, University of Groningen, Hanzeplein 1, 9713, GZ, Groningen, The Netherlands

Full list of author information is available at the end of the article



© The Author(s). 2020 **Open Access** This article is licensed under a Creative Commons Attribution 4.0 International License, which permits use, sharing, adaptation, distribution and reproduction in any medium or format, as long as you give appropriate credit to the original author(s) and the source, provide a link to the Creative Commons licence, and indicate if changes were made. The images or other third party material in this article are included in the article's Creative Commons licence, unless indicated otherwise in a credit line to the material. If material is not included in the article's Creative Commons licence and your intended use is not permitted by statutory regulation or exceeds the permitted use, you will need to obtain permission directly from the copyright holder. To view a copy of this licence, visit <http://creativecommons.org/licenses/by/4.0/>. The Creative Commons Public Domain Dedication waiver (<http://creativecommons.org/publicdomain/zero/1.0/>) applies to the data made available in this article, unless otherwise stated in a credit line to the data.



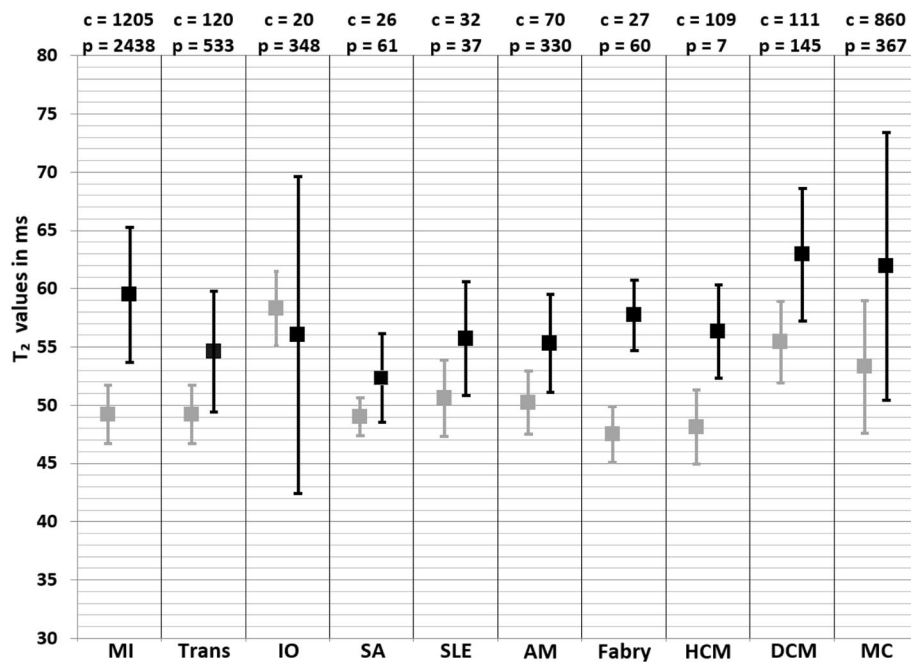

**Fig. 5** Weighted mean T2 values and weighted standard deviations (SD) of all included papers reporting T2 values of both patients (black squares) and controls (grey squares) measured at 1.5 T. The number of included patient (p) and control (c) measurements for each population is reported above the graph. MI myocardial infarction, Trans heart transplant, IO iron overload, SA sarcoidosis, SLE systemic lupus erythematosus, AM amyloidosis, HCM hypertrophic cardiomyopathy, DCM dilated cardiomyopathy, MC myocarditis



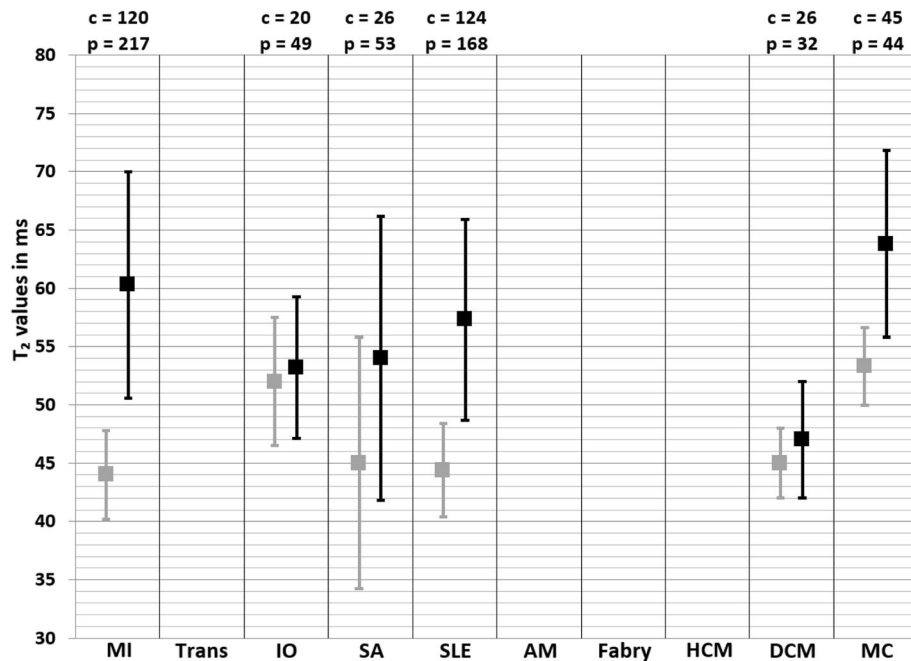

**Fig. 6** Weighted mean T2 values and weighted standard deviations (SD) of all included papers reporting T2 values of both patients (black squares) and controls (grey squares) measured at 3 T. The number of included patient (p) and control (c) measurements for each population is reported above the graph. MI myocardial infarction, Trans heart transplant, IO iron overload, SA sarcoidosis, SLE systemic lupus erythematosus, AM amyloidosis, HCM hypertrophic cardiomyopathy, DCM dilated cardiomyopathy, MC myocarditis